Craniofacial Ireland
RECONSTRUCTING FUTURES

NATIONAL PAEDIATRIC CRANIOFACIAL CENTRE
Sagittal Craniosynostosis
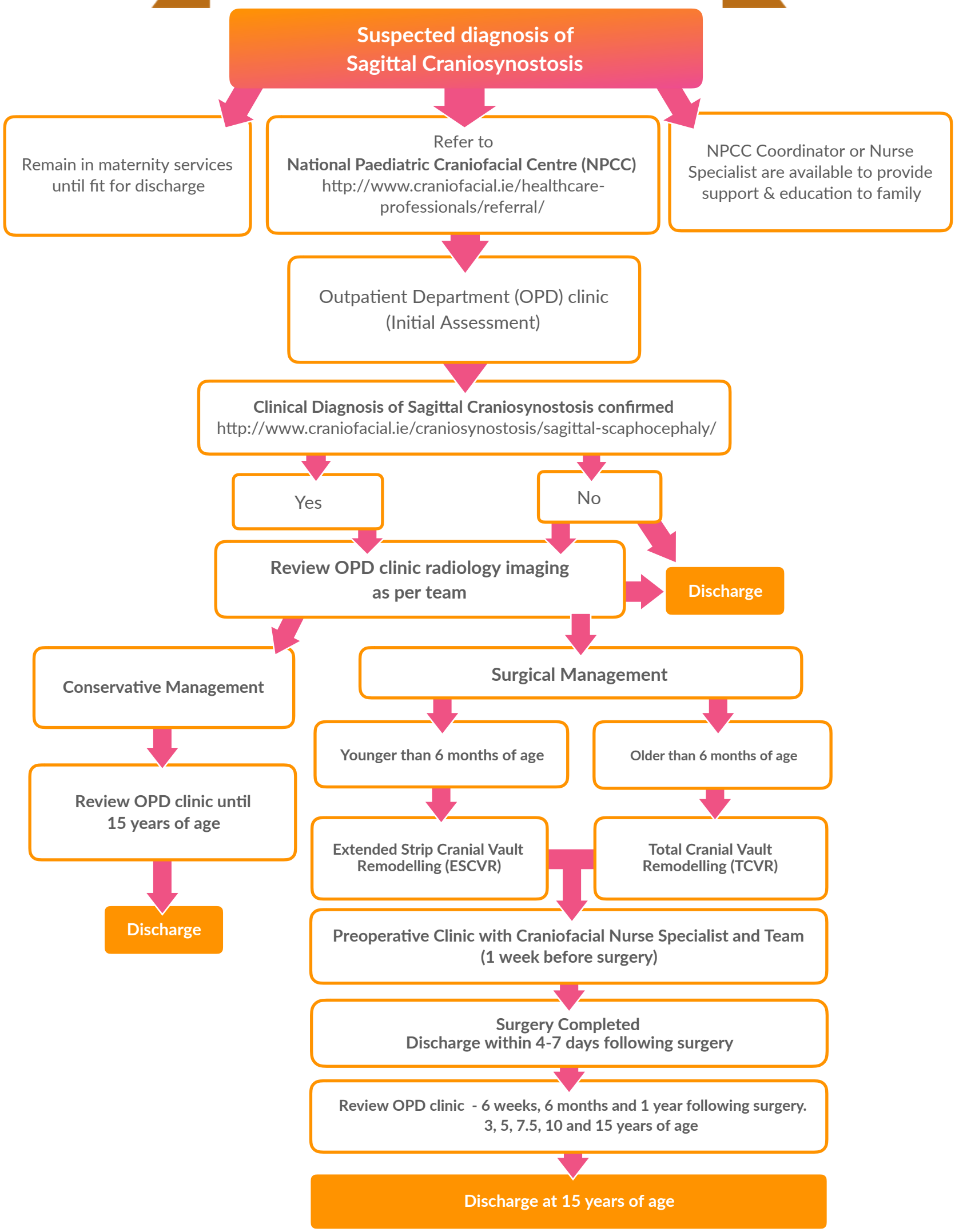
Care Pathway